

Severe Hypoxemia during Mechanical Ventilation after an Elective Bentall Procedure: A Case Report

Konstantinos Giakoumidakis 1,*

¹Cardiac Surgery Intensive Care Unit, Evangelismos General Hospital of Athens, Athens, Greece

ARTICLE INFO	A B S T R A C T
Article Type: Case Report	Acute Hypoxemic Respiratory Failure (AHRF) during mechanical ventilation on high fraction of inspired oxygen is an unusual manifestation of respiratory insufficiency after an elective cardiac surgical procedure. A 68-year old man who had developed AHRF during his mechanical ventilatory support after an elective Bentall procedure was reported. Increased duration of cardiopulmonary bypass in conjunction with his hemodynamic instability and tissue hypo-perfusion during the early postoperative period were the main reasons for the acute respiratory failure onset accompanied by severe hypoxemia. A slow oxygenation improvement was observed after the implementation of specific interventions for arterial pressure and heart rhythm stabilization. Considering the patient's clear chest x-ray findings, it was supposed that he had progressed to type IV respiratory failure. Hemodynamic stabilization and improvement of tissue perfusion could treat the underlying cause of the patient's acute respiratory failure.
Article History: Received: 25 Mar 2015 Accepted: 16 Jun 2015	
Keywords: Aorta Cardiovascular Surgical Procedures Case Report Respiratory Insufficiency	

► *Implication for health policy/practice/research/medical education:*

The present case report highlights the development of acute hypoxemic respiratory failure due to low cardiac output and tissue hypo-perfusion (type IV respiratory failure) during the early postoperative period of a major surgical procedure on cardiopulmonary bypass. The knowledge of this non-frequent pulmonary complication allows clinicians to take measures for the effective patient management.

Introduction

Postoperative pulmonary complications are the most frequent and significant contributors to morbidity, mortality, and healthcare costs (1). These complications have been reported to be associated with several perioperative factors, including older age, history of pulmonary disease and smoking, previous cardiac surgery, application and duration of Cardiopulmonary Bypass (CPB), median sternotomy, administration of anesthetics, neuromuscular relaxants, and sedatives, fluid imbalance, delayed tracheal extubation, systemic inflammatory response, intraoperative phrenic nerve injury, and postoperative acute kidney injury (2, 3). Acute Hypoxemic Respiratory Failure (AHRF) is a significant pulmonary complication following cardiac surgical procedures (4). Although cardiac pulmonary edema, atelectasis, acute lung injury, exacerbation of chronic obstructive pulmonary disease, pneumonia, pneumothorax, pleural effusions, pulmonary embolism, and phrenic nerve injury are the main causes of AHRF after cardiac surgery (4-6), this condition with a partial pressure of oxygen (PaO2) < 60 mmHg on a fraction of inspired oxygen (FiO2) of 0.5 (PaO2/FiO2 \leq 120) can occur during mechanical ventilatory support in up to 10% of the patients undergoing surgery on CPB. This usually results from a severe perioperative cardiopulmonary insult, such as long duration of CPB and postoperative low cardiac output syndrome (2).

In the present case report, we describe a man who developed AHRF with an extremely low PaO2 during mechanical ventilation under intravenous sedation, an infrequent complication after an elective cardiac surgical procedure (2, 3).

2. Case Presentation

A 68-year old man was admitted to the cardiac surgery Intensive Care Unit (ICU) of our tertiary hospital in Athens,

^{*}Corresponding author: Konstantinos Giakoumidakis, Cardiac Surgery Intensive Care Unit, Evangelismos General Hospital of Athens, 45 - 47 Ipsilantou Street, 10646, Athens, Greece, Tel: 0030-6973793489, Fax: 0030-2132041987, *E-mail:* kongiakoumidakis@gmail.com

Greece after an elective Bentall procedure due to ascending aortic aneurysm in conjunction with a malfunctioning aortic valve. The patient had undergone aortic valve replacement 10 years ago and his medical history revealed no lung diseases. Besides, he was not an active smoker during the last 10 years.

The duration of Bentall surgical procedure and CPB was 440 and 227 minutes, respectively. In addition, aortic cross clamping time was 154 minutes. A total of six units of red blood cells, 15 units of platelets, and 2.5 liter of crystalloids were given intraoperatively. As aforementioned, after completion of the surgical procedure, the patient was admitted to the cardiac surgery ICU of our center and was managed postoperatively with the intensive care protocol of our ICU. Specifically, the patient was placed on a volume-cycled respirator for total ventilatory support under intravenous sedation with propofol (25 µg/kg/min) with the following settings: FiO2: 1.0, tidal volume: 650 ml, respiratory rate: 12 breaths/min, and 5 cmH2O of Positive End Expiratory Pressure (PEEP). Also, the following signs were evaluated at his ICU arrival: arterial blood pressure (systolic/diastolic/mean): 100/40/60 mmHg, central venous pressure: 5 mmHg, heart rate: 110 beats/min, percutaneous oxygen saturation (SpO2): 99%, and body temperature: 34.6 °C. During the early postoperative period, despite his inotropic (dobutamine, 4µg/kg/min), vasopressor (norepinephrine, 1.1 µg/kg/min), and antiarrhytmic (amiodarone, 150 mg over the first 10 min followed by 360 mg over the next 6 hours) support, the patient was hemodynamically unstable with low mean arterial pressure, supraventricular tachycardia, and copious urine output, not responsive to intravenously administered diuretics (furosemide) and fluids. Moreover, we attempted to place Swan-Ganz catheter, but this effort was deemed ineffective due to ventricular arrhythmia.

In addition, a baseline chest x-ray was performed, which was clear (Figure 1). At almost six hours after his ICU admission, the patient suddenly presented severe oxygen desaturation (SpO2 75%) during mechanical ventilatory support on 0.7 FiO2 with the following findings from the arterial blood gas test: PaO2: 39.1 mmHg, partial pressure of carbon dioxide (PaCO2): 36.6 mmHg, and pH: 7.39. We immediately applied measures for the acute respiratory insufficiency management, including increasing FiO2 to 1.0 on ventilator, ensuring of adequate intravenous sedation, physical examination, and chest x-ray. In addition, we confirmed the proper position of the endotracheal tube and ensured adequate ventilator function and settings. Physical examination of both respiratory and cardiovascular systems in conjunction with chest x-ray (Figure 2) revealed no pathological findings indicative of pneumothorax, atelectasis, pleural effusion, acute pulmonary edema, pneumonia, pulmonary embolism, and acute lung injury, including acute respiratory distress syndrome and cardiac tamponade. Simultaneously, we tried to stabilize the patient's heart rhythm and rate by administration of esmolol (initial dose of 500 µg/kg/min over 1 min followed by maintenance dose of 50 μ g/kg/min) through continuous intravenous infusion, replacing amiodarone. Also, in order to increase the arterial blood pressure and maintain satisfactory cardiac

output and tissue perfusion, we increased the intravenously administered dose of norepinephrine and fluids (colloids and crystalloids). Finally, the patient presented a significantly slow oxygenation improvement with PaO2 > 80 mmHg on 1.0 FiO2 seven hours after the above-mentioned acute respiratory insufficiency episode.

3. Discussion

Although AHRF is a frequent complication in patients undergoing surgery on CPB, presence of severe hypoxemia during mechanical ventilation is a fairly uncommon condition during the early postoperative period. Prolonged duration of CPB and postoperative low cardiac output syndrome are the main risk factors of this poor respiratory outcome (2, 3).

Our patient was at a high risk of respiratory complications postoperatively. Specifically, he had a significantly long CPB duration due to his high operative severity and he was hemodynamically unstable during the early postoperative period with accompanying low cardiac output. Nevertheless, it is worth mentioning that our patient had a clear x-ray despite his severe and persistent hypoxemia on high FiO2 levels during his mechanical ventilatory support. He might have developed type IV respiratory failure, which occurs in the patients who are in shock or hypoperfusion states without the

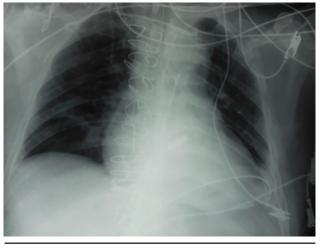

Figure 1. Baseline Chest x-Ray

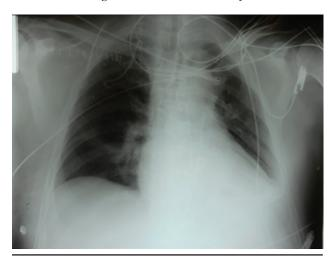

Figure 2. Chest x-Ray During Hypoxemia

associated pulmonary problems (5). Our claim was strengthened by the PaO2 improvement after achievement of hemodynamic stabilization. Generally, response to hypoxemia depends on patients' ability to recognize the hypoxemic state. Then, in order to increase cardiac output and minute ventilation to improve the situation, peripheral chemoreceptors located in the arch of aorta and at the bifurcation of carotid artery send different signals to the brain (7).

We ought to differentiate our case from the patients who develop acute respiratory failure after an operation for type A aortic dissection. These patients undergo an emergency surgery, which is associated with significantly increased probability of occurrence of postoperative pulmonary complications (1). In addition, acute respiratory failure is the clinical consequence of an increase in permeability of the alveolar capillary membrane and might be related to the diffuse inflammatory response observed in acute type A dissection patients (8).

3.1. Conclusion

In conclusion, AHRF on mechanical ventilatory support with clear chest x-ray and without pulmonary pathological findings could present due to low cardiac output and tissue hypo-perfusion during the early postoperative period of a major surgery, such as operation on aorta using CPB. Clinicians, including intensivists and critical care nurses, may improve tissue oxygenation and treat the underlying cause of respiratory failure through early identification of this life-threatening condition and taking measures for ensuring normal hemodynamic parameters and adequate tissue perfusion.

Acknowledgements

There is no acknowledgement.

Authors' Contribution

Konstantinos Giakoumidakis was responsible for data collection, manuscript preparation, and results interpretation.

Funding/Support

There is no support.

Financial Disclosure

There is no financial disclosure.

References

- 1. Wynne R, Botti M. Postoperative pulmonary dysfunction in adults after cardiac surgery with cardiopulmonary bypass: clinical significance and implications for practice. *Am J Crit Care.* 2004;**13**(5):384-93.
- 2. Bojar RM. *Manual of perioperative care in adult cardiac surgery*. John Wiley & Sons; 2011.
- Ji Q, Mei Y, Wang X, Feng J, Cai J, Ding W. Risk factors for pulmonary complications following cardiac surgery with cardiopulmonary bypass. *Int J Med Sci.* 2013;10(11):1578-83.
- Nakazato K, Takeda S, Tanaka K, Sakamoto A. Aggressive treatment with noninvasive ventilation for mild acute hypoxemic respiratory failure after cardiovascular surgery: retrospective observational study. J Cardiothorac Surg. 2012;7:41.
- 5. Markou NK, Myrianthefs PM, Baltopoulos GJ. Respiratory failure: an overview. *Crit Care Nurs Q.* 2004;**27**(4):353-79.
- 6. Weissman C. Pulmonary complications after cardiac surgery. *Semin Cardiothorac Vasc Anesth.* 2004;8(3):185-211.
- 7. Neema PK. Respiratory failure. Indian J Anaesth. 2003;47(5):360-6.
- Girdauskas E, Kuntze T, Borger MA, Rohrich K, Schmitt D, Fassl J, et al. Acute respiratory dysfunction after surgery for acute type A aortic dissection. Eur J Cardiothorac Surg. 2010;37(3):691-6.